

Root Coverage for the treatment of Gingival Recession

Alloderm® acellular dermal matrix
Allograft substitute for autogenous connective tissue

Drs. Alan Rosenfeld and George Mandelaris
Diplomates, American Board of Periodontology

Gingival Recession #9 -11

Root coverage via Alloderm® acellular dermal matrix



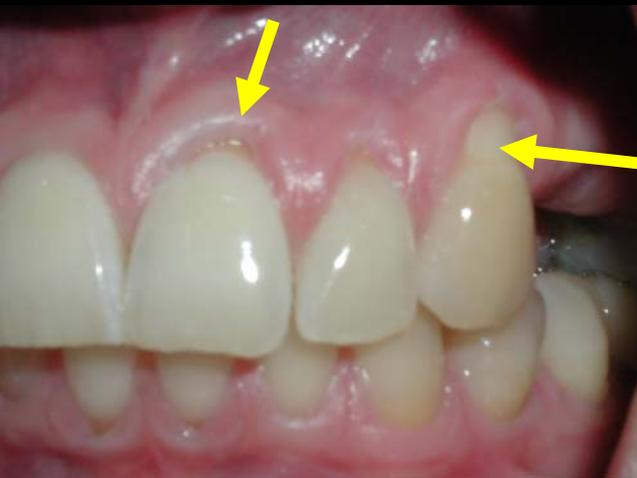

Gingival recession
Root surface exposed
(yellow arrow)



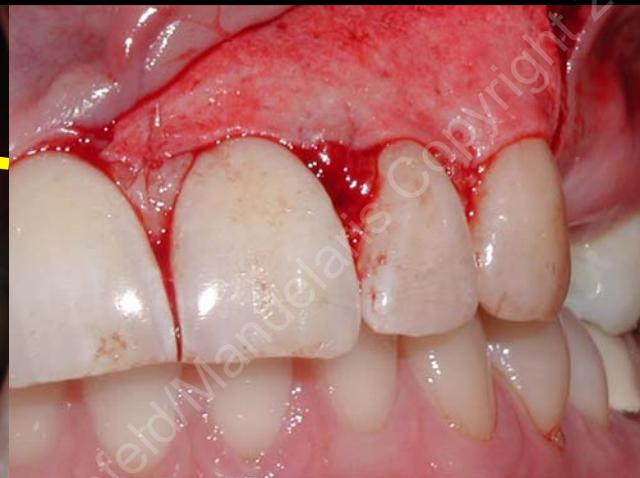

Alloderm sutured into place
Donor site from patient has
been avoided.



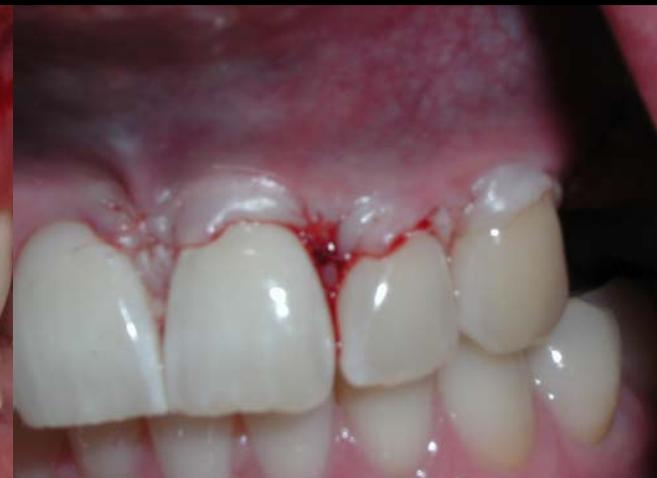

Original tissue has been
advanced to cover graft.
Microsurgical dissolving
sutures have been used.

Gingival Recession #9 -11

Root coverage via Alloderm® acellular dermal matrix

Initial



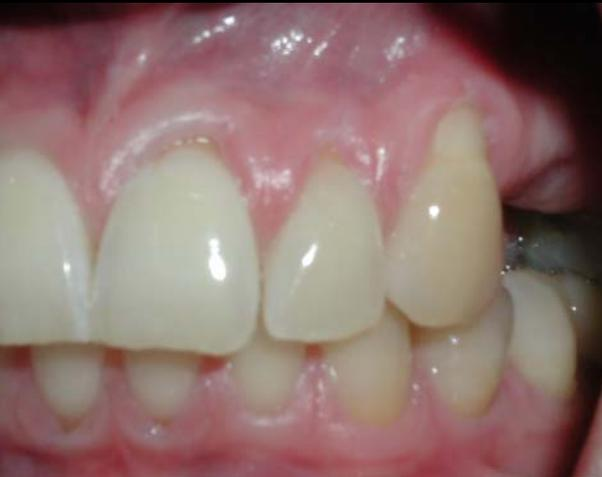

3 months post surgery



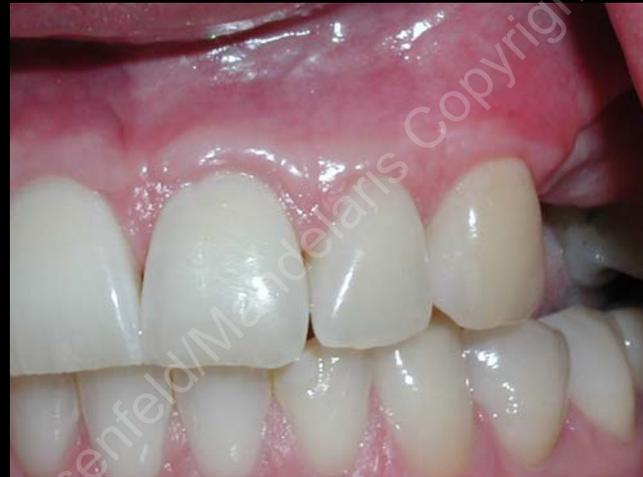

3 years post surgery



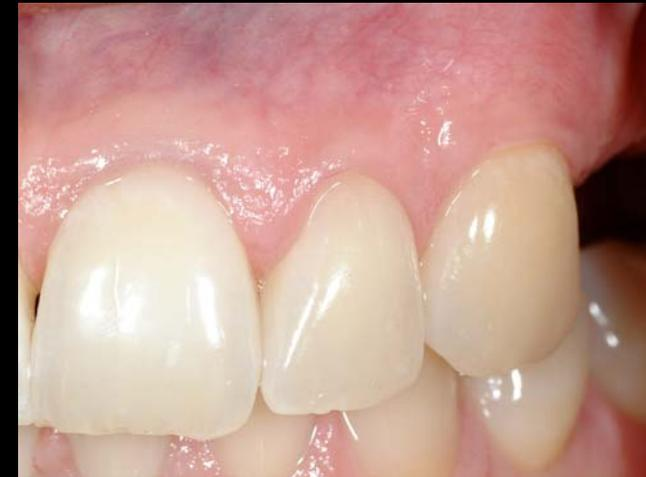

Complete root coverage had been achieved for patient for all teeth treated.

Results have held stable for >3 years to date.