2 Mandibular Anterior Implants To Support A Removable Denture

The Contemporary Standard of Care For Removable Appliances in Edentulous Jaws

Drs. Alan Rosenfeld and George Mandelaris
Diplomates, American Board of Periodontology

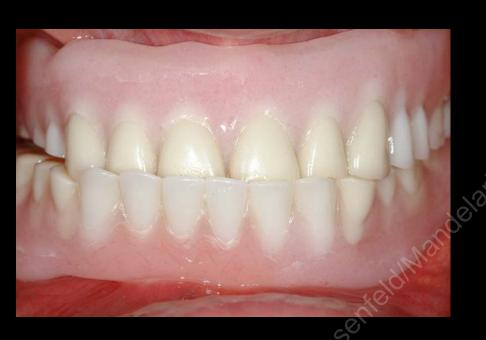

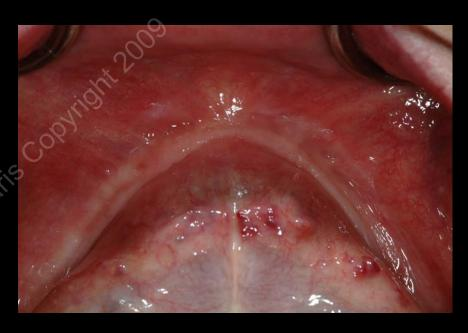

Initial Exam: Patient with ill fitting, old dentures that are not retentive

Initial clinical photo

Treatment = remake dentures and place 2 implant in the lower jaw to help retain a mandibular denture

Edentulous mandibular (lower) arch shown here with advanced bone resorption.

The Diagnostic Phase

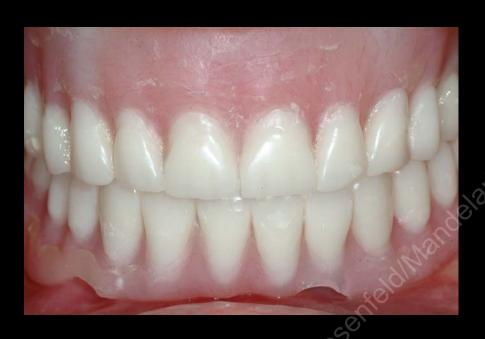

• The patients upper and lower dentures are remade first to establish proper lip support, speech and anatomic orientation of the teeth so that implant planning can occur with the knowing where teeth and the prosthesis should be ideally end up.

This represents prosthetically directed implant planning. Planning with the end in mind before the surgery occurs so a road map can be set as to how that end point gets achieved.

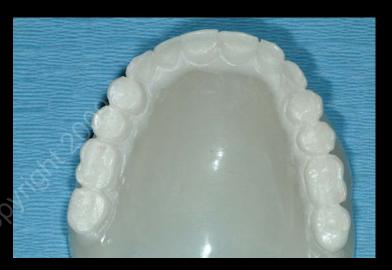

• The new dentures are then converted into scanning appliances which will show up on the CT scan.

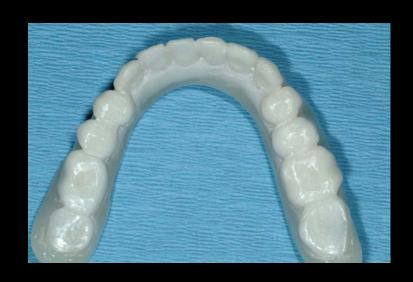

CT scan analysis for presurgical planning

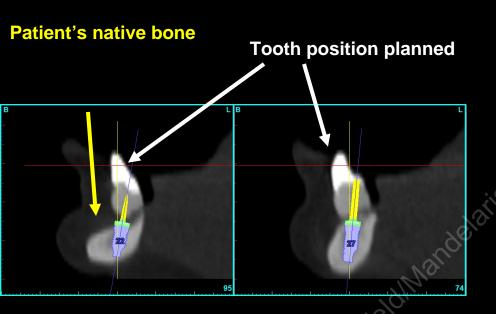

Cross section views of the implant positions.

Note the adequate bone width to accommodate the planned dental implant at this position.

Virtual (3D) CT scan implant planning

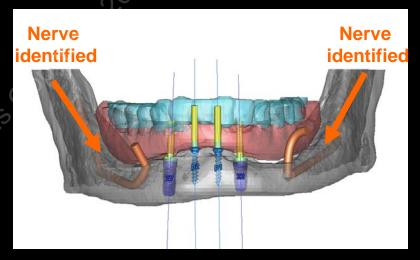

- Three dimensional reconstruction demonstrating planned implant positioning for this patient. 2 Implants will be placed. A CT based computer generated surgical guide will be used for precise implant placement.
- Two implants will be used to support a lower denture thereby securing in place during eating, talking and smiling activities. The implants will also help to maintain the remaining bone for this patient <u>LONG-TERM</u>.
- Position of nerves are highlighted in orange for safety in planning surgery.

CT Scan plan and 3D implant planning

CT guided surgery will be utilized to ensure precise implant placement



CT scan technology utilized to create virtual duplicate of the patients jawbone (red arrows) and a surgical guide developed (yellow arrow) from patients CT scan plan to ensure precise, accurate & safety in implant placement. The larger tubes represent where the implants will be placed while the smaller tubes are for stabilizing the guide.

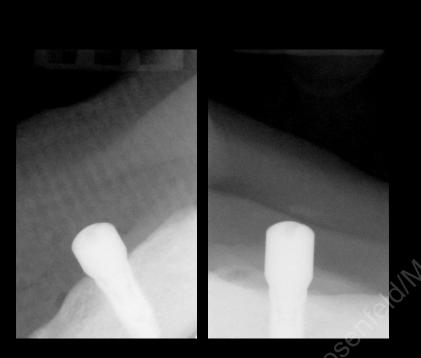



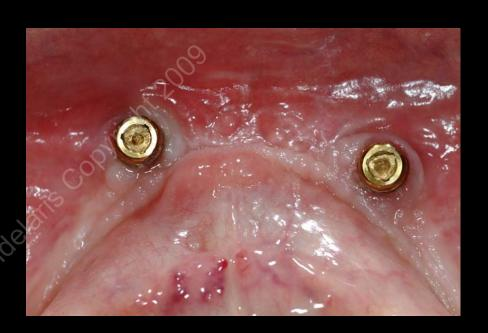

Final outcome of the two implants

Attachments (gold pieces shown here are called "locator" abutments) which connect to lower denture enabling its security and stability for the patient

New Maxillary Complete Denture & Mandibular Implant Supported Removable Denture

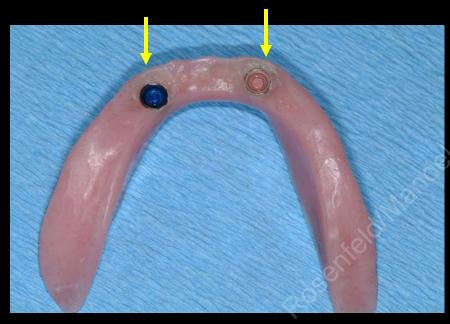

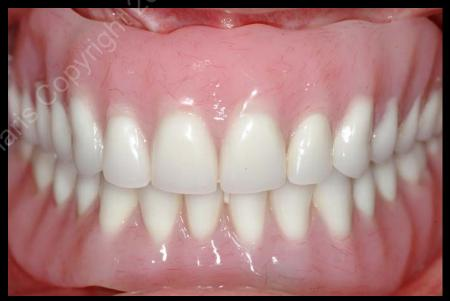

Mandibular denture is removable for the patient, but highly retentive due to the implants

This picture represents the undersurface of the Implant retained denture. There are two retention clips (yellow arrows) that attach to the gold implant abutments ("locators").

Mandibular implant retained removable denture prosthesis with attachments embedded within denture that the implants fit into

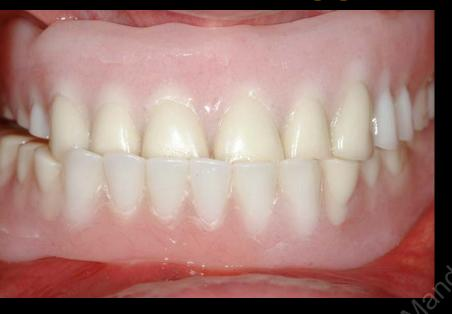

и т O к и

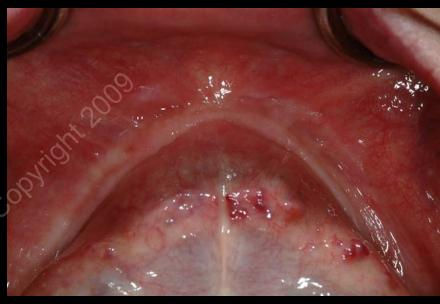

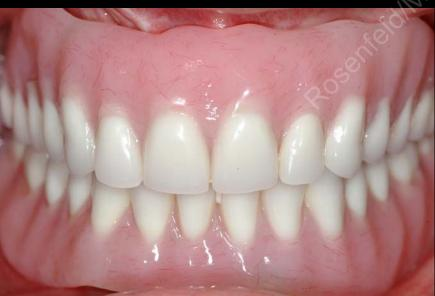

F T E R

