Complete oral rehabilitation using implant therapy and immediate occlusal loading

CT guided implant surgery and immediate provisionalization. The state of the art





Patient data

- 73 year old Caucasian female with a failing dentition. Chief complaint of wanting dental implants and the confidence to smile again.
- Multiple teeth recently extracted by her general dentist due to infections.
- Has only received sporadic dental care recently. Teeth are now beginning to hurt.
- Primary motivation: Wants to be able to smile in front of her grandchildren without feeling embarrassed or ashamed. Wants to be able to eat, smile and laugh with self confidence.



PERIODONTAL Surgical
Medicine SPECIALISTS

Initial Exam

3 weeks post extraction of hopeless teeth by her general dentist

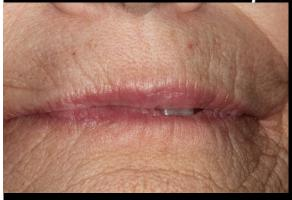

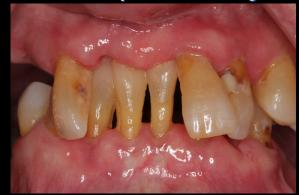

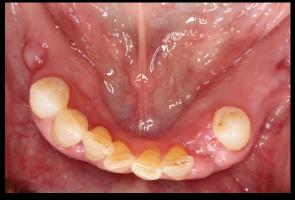



PERIODONTAL Surgical SPECIALISTS

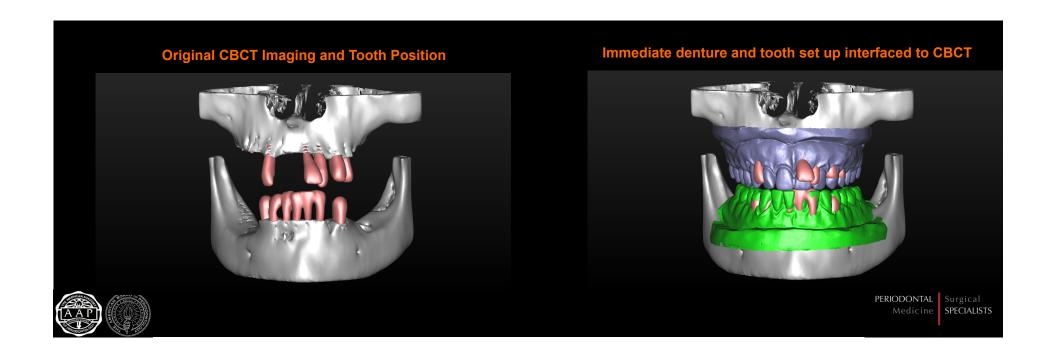

Maxilla

3D TREATMENT PLANNING

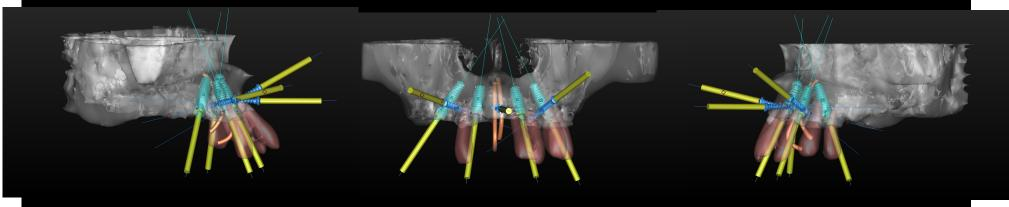



PERIODONTAL Surgical SPECIALISTS

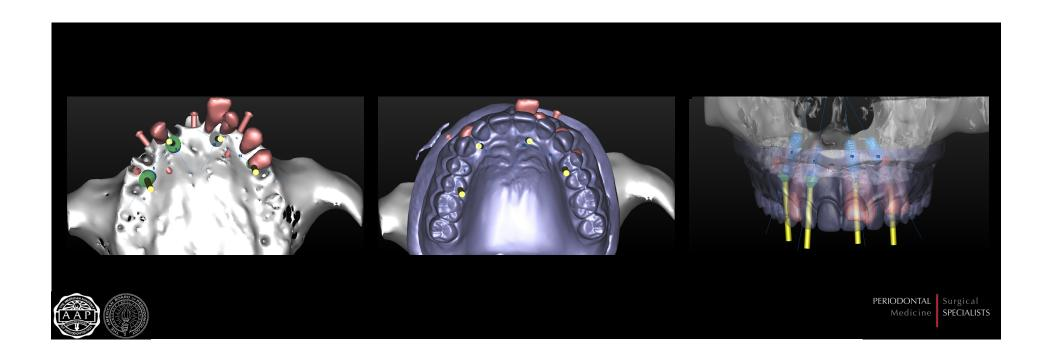

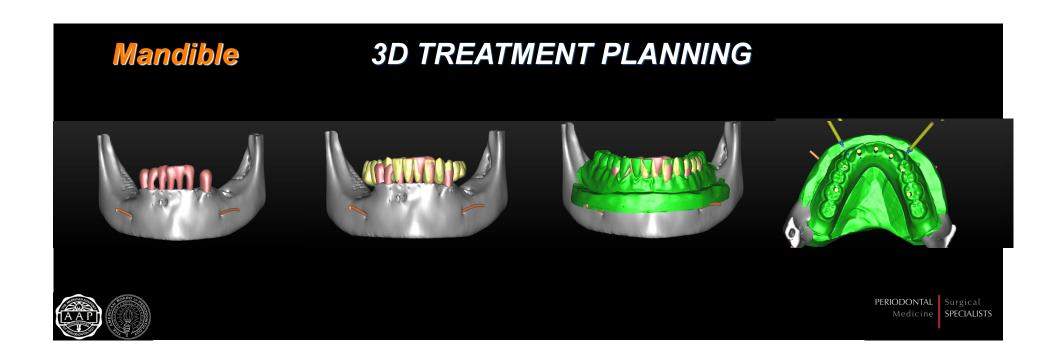

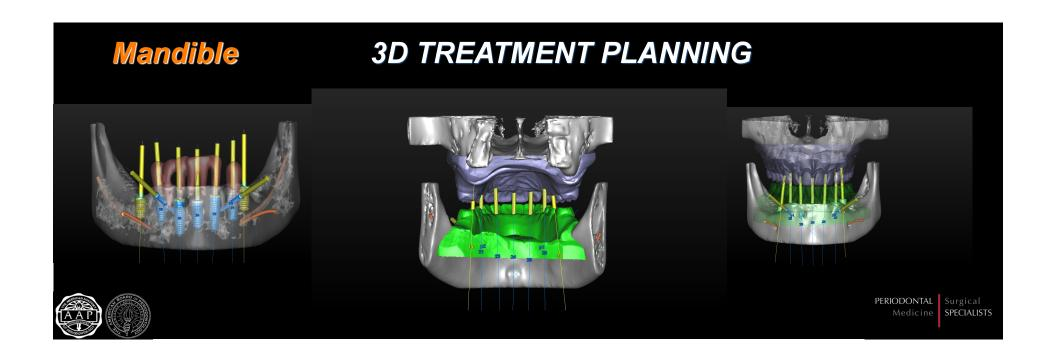

MEDICAL MODELING

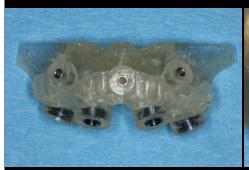



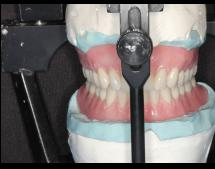

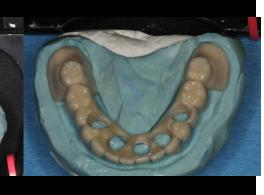



PERIODONTAL Surgical SPECIALISTS

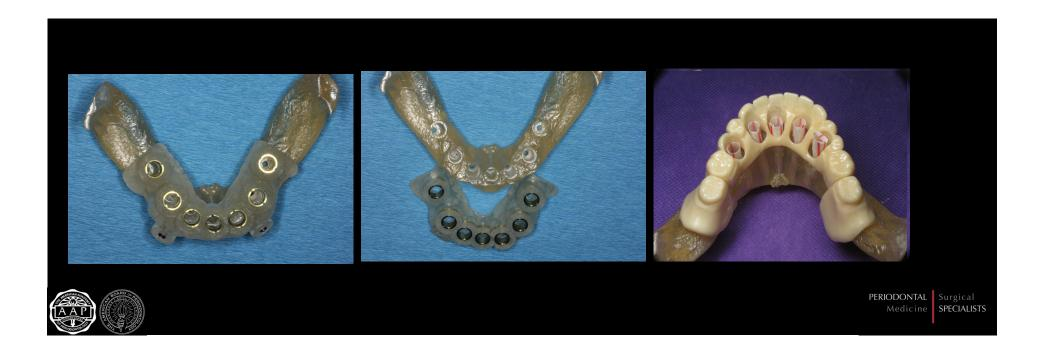

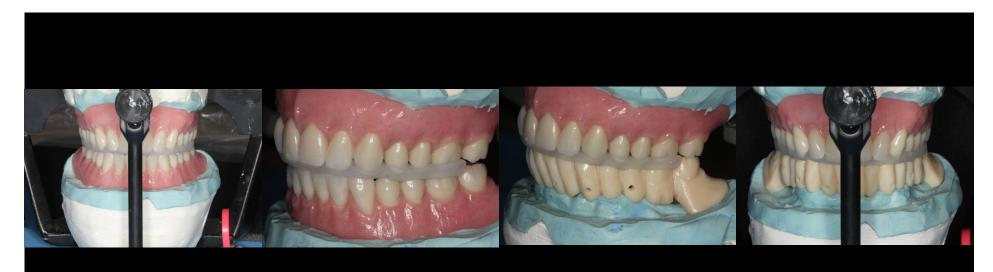



PERIODONTAL Surgical
Medicine SPECIALISTS

5 weeks post op

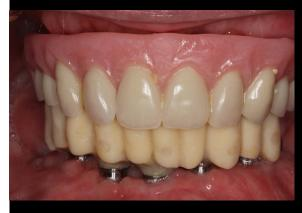

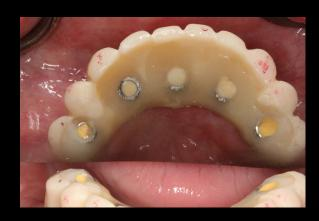

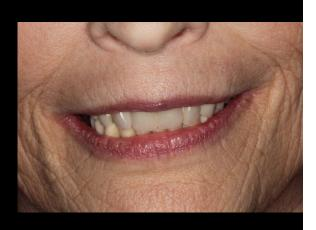





Post Surgical Prosthetic Phase

3-5 appointments needed

- 1. Impressions and wax up
- 2. Alignment jig to check original case set up
 - re-set, if needed
- 3. Bar try-in with tooth set up
 - evaluate tooth position, lip support, phoenetics, occlusion
 - re-set, if needed



4. Delivery of final prosthesis and any follow up care



5 weeks post surgical Panorex PERIODONTAL Surgical Specialists



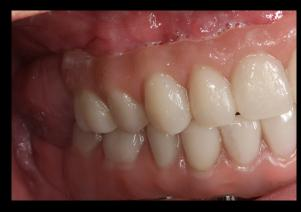

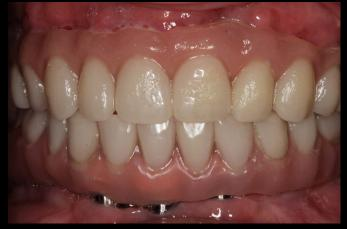

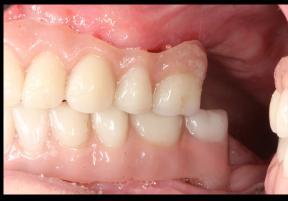



Restorative Doctor: Patrick Pendleton, DDS (Western Springs, IL)

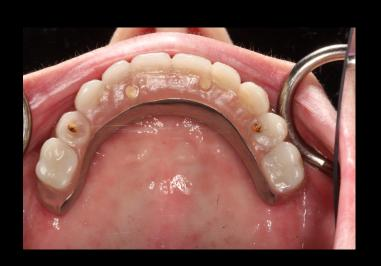

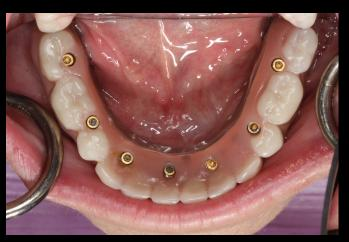



PERIODONTAL Surgical
Medicine SPECIALISTS